

Figure 1

RAWS - [Lapointe, Mark]									
File Edit Exam Personnel Tools Window Help		New Save Print Log Out X Close		Personnel Exams Edit Exams					
Select the personnel type. Type last name below.									
<p>Lapointe 17</p> <p>Patients:</p> <ul style="list-style-type: none"> <li>- Labbitte, Jeannine</li> <li>- Leckos, Donna</li> <li>- Lackos, Donna</li> <li>- Lackos, Donna</li> <li>- Ladson, David</li> <li>- Ladson, Jennifer</li> <li>- Ladson, Nicole</li> <li>- Laigle, Margaret</li> <li>- Lambert Chelsea</li> <li>- Lambert, Frances</li> <li>- Lancaster, Betty</li> <li>- Land, Annie</li> <li>- Lenders, Paul</li> <li>- Landin, Julie</li> <li>- Lane, Gwendolyn</li> <li>- Lane, Audrey</li> <li>- Lanford, John</li> <li>- Langley, Emma</li> <li>- Langley, Mattha</li> <li>- Lapointe, Mark</li> <li>- Larry, Pearson</li> <li>- Lasiter, Sarah</li> </ul>									
<p>14</p> <p>Title Mr Mark</p> <p>First Name Last Name Middle Name W</p> <p>SSN 123-45-6789 DOB 05/06/1972 MRN 4625512</p> <p>Gender Male Female</p>									

Figure 2

Patient		Request No. 5551212	
Exam Detail		Patient Details	
Ref By ml		Req Location Outpatient	
Referred By Pressly, Jennings Dr		Exam Date 10/6/00	
Exam Date 10/6/00		Read Date 10/30/00	
Clinical Notes		Stomach Pain	

Select an exam from the list on the left, assign procedures to the exam from the list below.	
<div>Alford, Darrell</div> <div>Barnett, Edna</div> <div>Blackwell, Ella</div> <div>Carroll, Fay</div> <div>Deal, Donna</div> <div>Edwards, Shareon</div> <div>Gingress, Richard</div> <div>Kelly, Maida</div> <div>Lapointe, Mark W</div> <div>Pearson, Larry</div>	<div>CT Scan</div> <div>Mammogram 30</div> <div>MRI</div> <div>Nuclear Med</div> <div>Ultrasound</div> <div>X-Ray</div> <div>ABDOMEN FLAT AND UPRIGHT abdominal series 42</div> <div>Acromioclavicular Joint</div> <div>Additional views, mammogram</div> <div>Ap Chest</div> <div>BA ENEMA</div> <div>BE W AIR CONTRAST</div> <div>Bilateral Ankles</div> <div>Bilateral Elbows</div> <div>Bilateral Feet</div> <div>Bilateral Femurs</div> <div>Bilateral Hands</div> <div>Bilateral Heels</div>

Procedures	Status	Date Requested	Status Modified
abdominal series	Pending	9/26/00 10:41:13 AM	9/26/00 10:59:49 AM

Figure 3

File Edit View Options Help

UnRead Save Print Close Exit

Zoom Images

More> One Touch Reporting

Send

Alford, Darrell

Barnett, Ethel

Blackwell, Ella

Carroll, Fay

Deal, Donna

Edwards, Sharon

Gingress, Richard

Kelly, Maida

Lapointe, Mark W

Pearson, Larry

ABDOMINAL SERIES: Abdominal series examination demonstrates clear lung fields. The bowel gas pattern is unremarkable with normal definition of the psoas margins. Flank stripes appear well defined. Bony structures are intact as visualized. No evidence of free air accumulation or abnormal bowel gas collection is detected.

Impression: Abdominal series within normal limits.

Images

File UnRead

Abdominal series Pending

Figure 4

54

440

Figure 4

RAMS - [Lapointe, Mark W - 5551212, 10/06/2000 00:00]

UnRead ExamView

Patients

Alford, Dairrell  
Barnett, Edna  
Blackwell, Ella  
Carroll, Fay  
Deal, Donna  
Edwards, Shareon  
Gingrass, Richard  
Kelly, Mailla  
Lapointe, Mark W  
Pearson, Larry

5551212 10/06/2000 00:00

Abdominal series Pending

46

One Touch Reporting

Abdomen

Abdominal Episcopy  
Bladder  
Colon  
Extremities  
Gastrointestinal  
Genitourinary  
Head and Neck  
Intestines  
Liver/Gallbladder  
Lymphatic  
Musculoskeletal  
Neurological  
Pelvic  
Respiratory  
Skin  
Soft Tissue  
Upper Extremity  
Vascular

Normal Abdominal series

46

44

Figure 5

<b>RAMS - Lapointe, Mark W - 5551212 - 10/06/2000 00:00</b>	
<b>UnRead</b> Patch More... One Touch Reporting Send	<p><b>ABDOMINAL SERIES:</b> Abdominal series examination demonstrates clear lung fields. The bowel gas pattern is unremarkable with normal definition of the psoas margins. Flank stripes appear well defined. Bony structures are intact as visualized. No evidence of free air accumulation or abnormal bowel gas collection is detected.</p> <p>Impression: Abdominal series within normal limits.</p>
Alford, Darrell Barnett, Edna Blackwell, Ella Carroll, Fay Deal, Donna Edwards, Shareon Gignass, Richard Kelly, Maida Lapointe, Mark W Pearson, Lany	<p> <input type="checkbox"/> abdominal series Pending  <input type="checkbox"/> pending  <input type="checkbox"/> Status  <input type="checkbox"/> Status Modified                  Date Requested 9/26/00 10:41:13 AM                  Date Modified 9/26/00 10:59:49 AM             </p>

Figure 6



RAMS - [Edit Tree]

File Edit Exam Personnel Tools Window Help

New Save Print Log Out Close Exam Edit Exam Remove Move Rename Redraw Revert

- Abdomen
  - Normal Abdomen
  - Normal Abdominal series**
  - Small bowel obstruction
  - Partial small bowel obstruction
  - Ileus
  - Probable ileus
  - Abdominal Ultrasound
  - Abdominal CT
  - Abdominal CT Scan
- Chest
- Cranial CT
- Extremity CT
- Gastrointestinal
- Genitourinary
- Head and Neck
- Interventional and Vascular
- Lower Extremity
- Mammograms
- MRI
- Nuclear Medicine
- Spine
- Spine CT
- Ultrasound
- Upper Extremity
- Operative Fluoroscopy
- Procedures \ Notes

Editing: Normal Abdominal series

Detail

ABDOMINAL SERIES Abdominal series examination demonstrates clear lung fields. The bowel gas pattern is unremarkable with normal definition of the psoas margins. Flank stripes appear well defined. Bony structures are intact as visualized. No evidence of free air accumulation or abnormal bowel gas collection is detected.

Impression: Abdominal series within normal limits.

Add New

Name Color

Figure 7

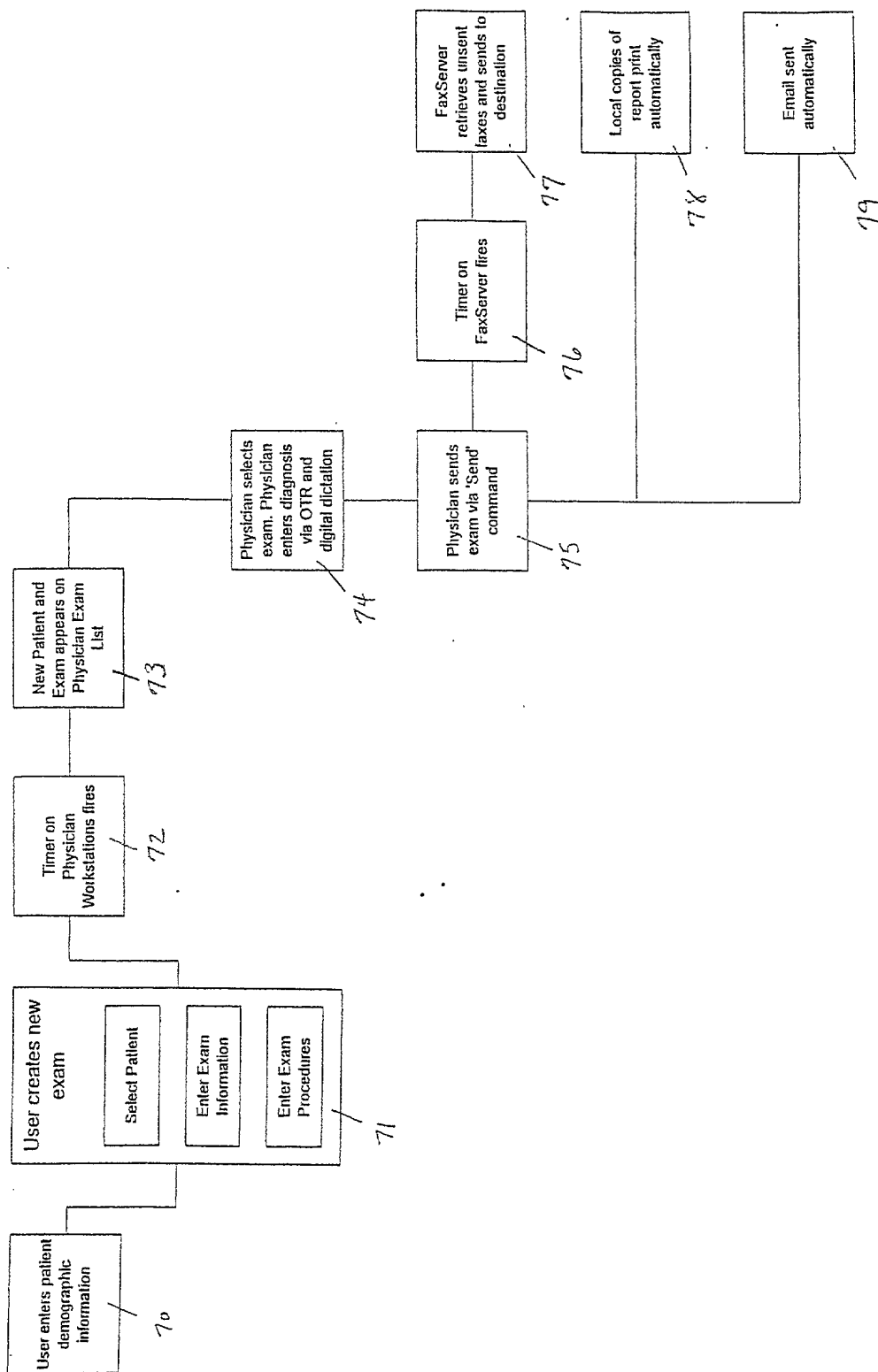

Figure 8